

Appendix avseende referensbilder av mitoser, kärnatypi och vaskulär invasion, tillhörande KVASt Bröst dokument

med tillstånd av Sten Thorstenson

Version 2 – 2025-06-17

Mitoser

svart pil = mitos



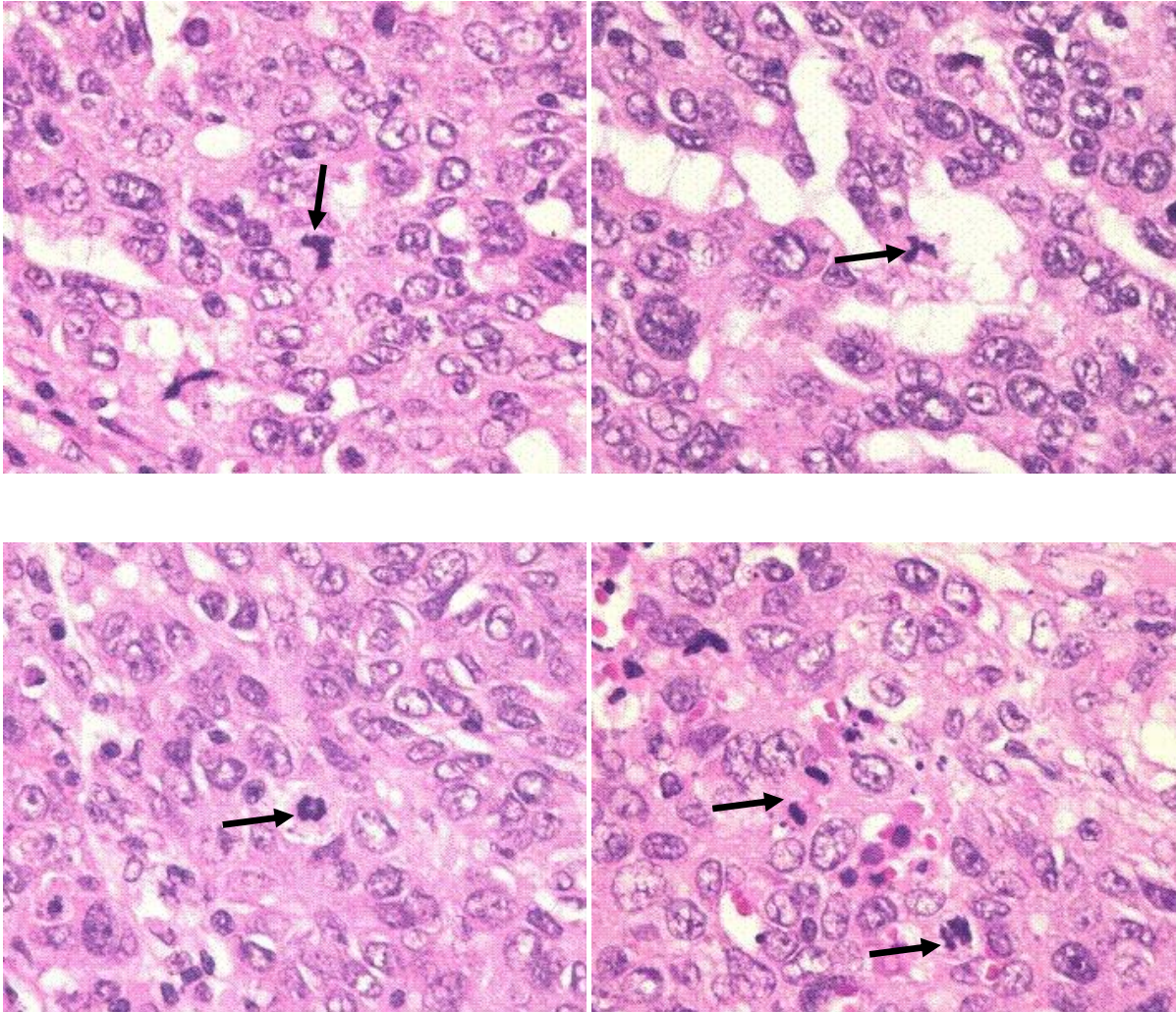

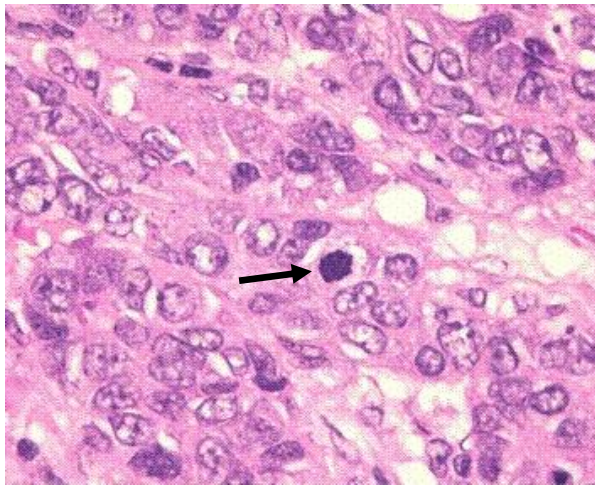

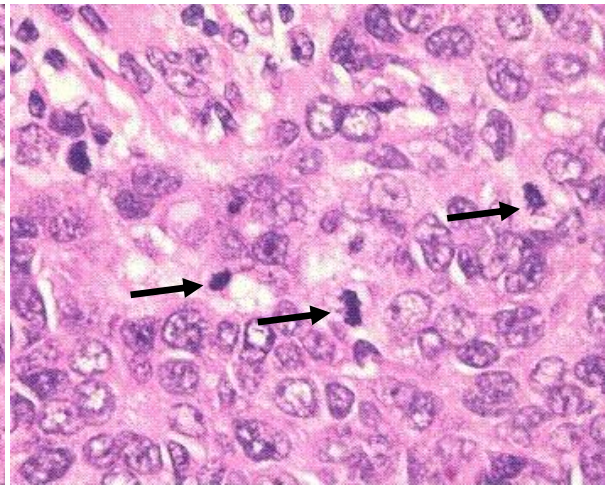

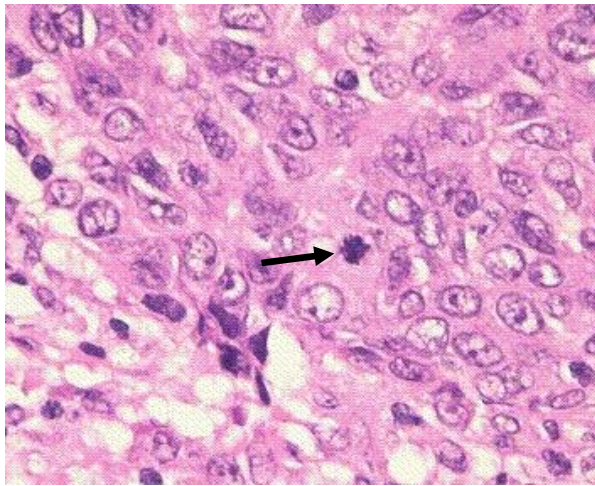

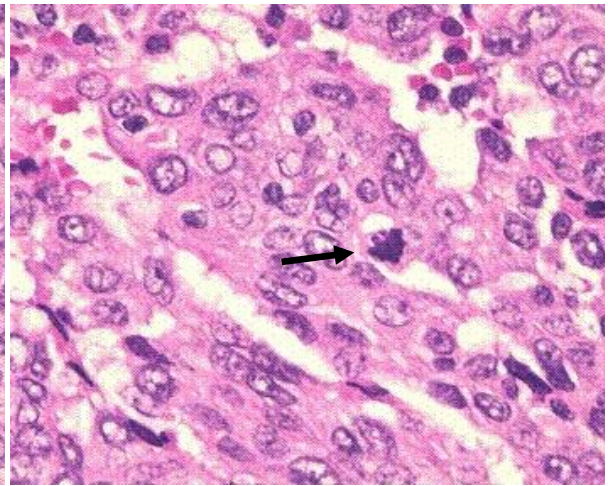

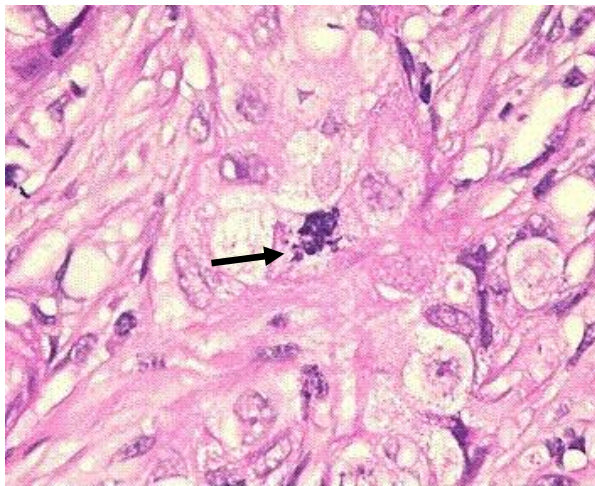

Ej mitoser

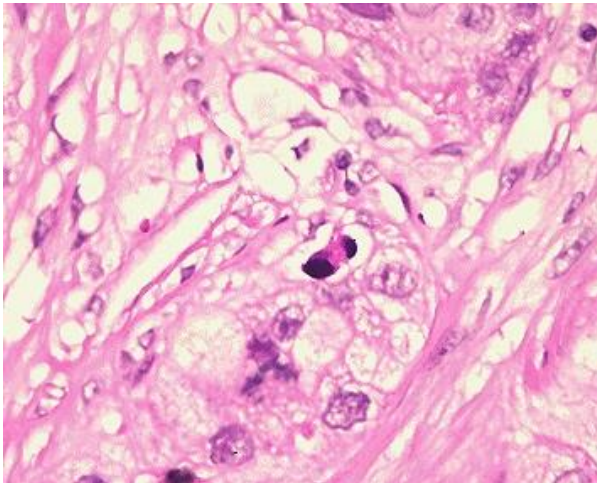

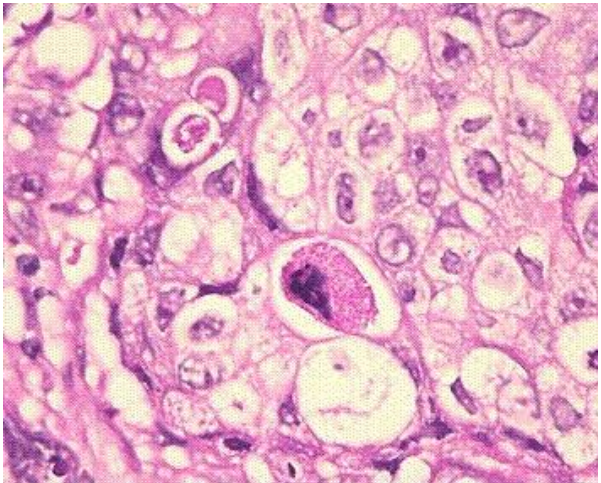

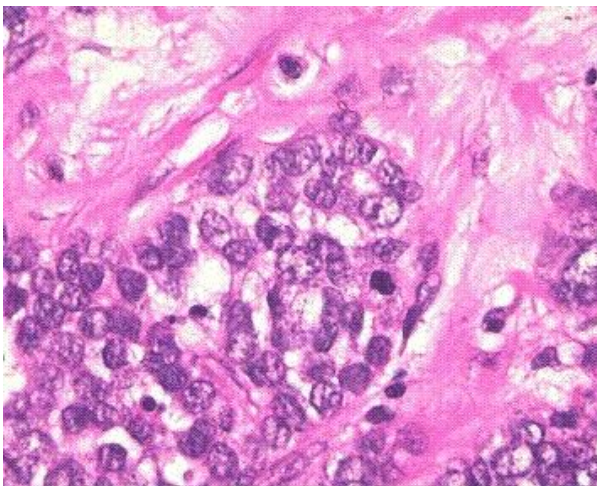

Kärnatypi

Kärnatypi grad 1 (första bilden referens)

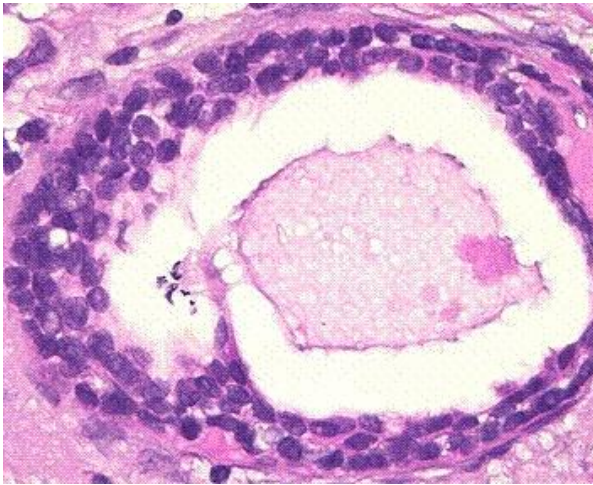

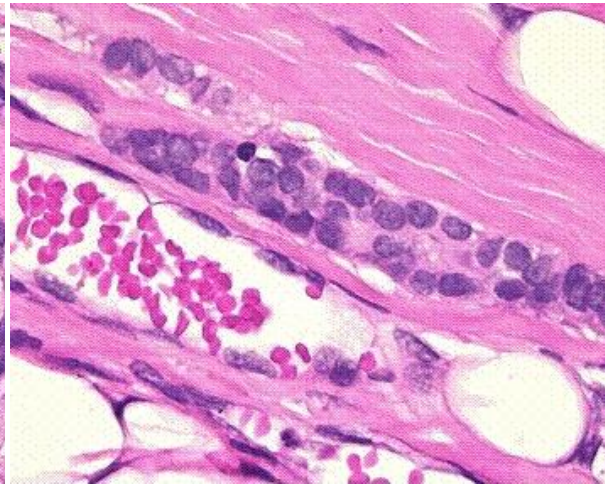

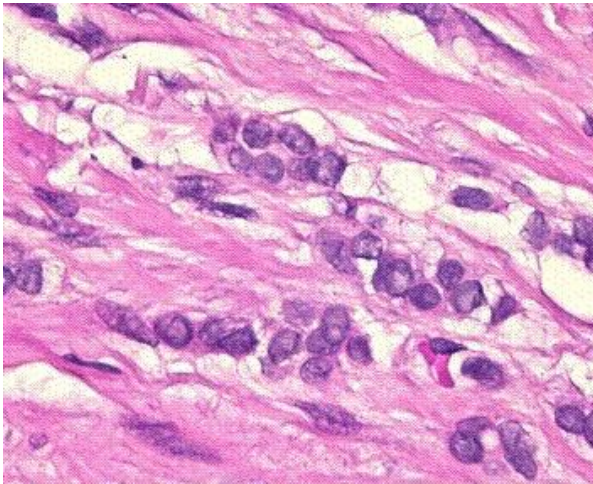

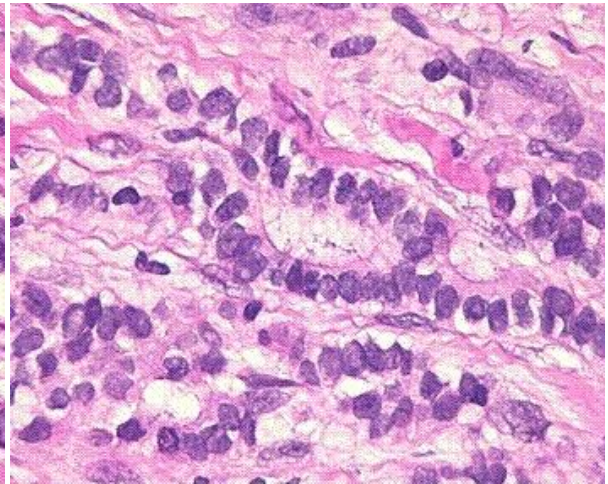

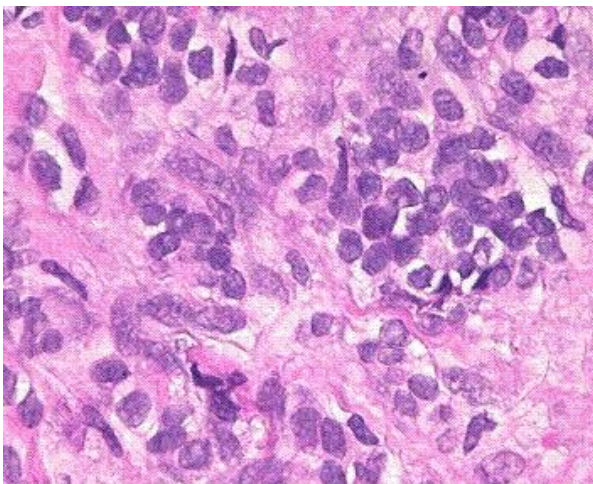

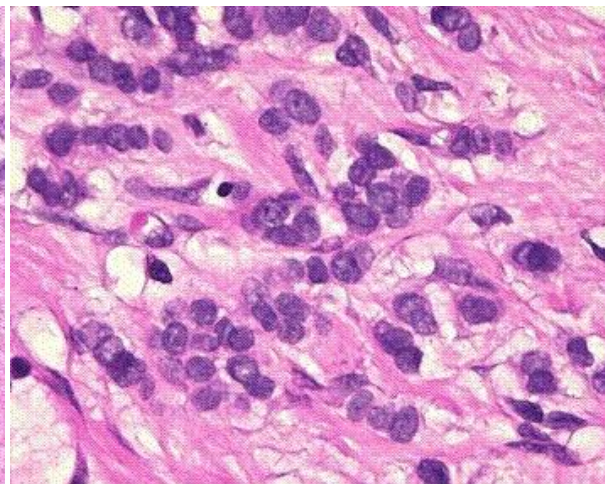

Kärnatypi grad 2 (första och sjunde bilden referens)





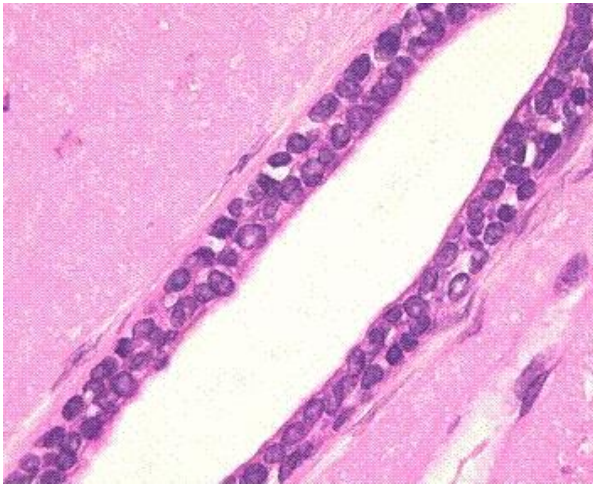

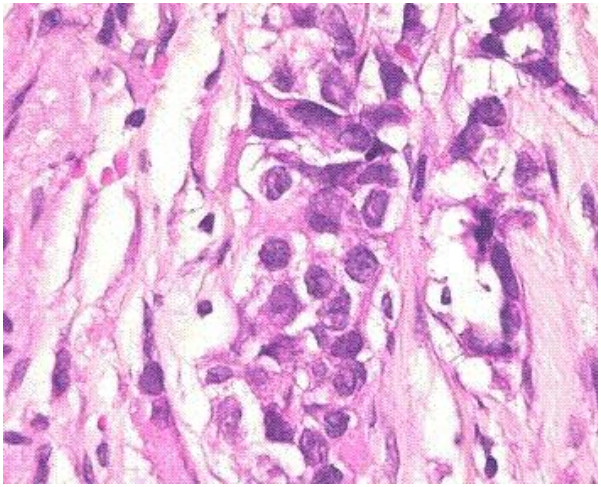

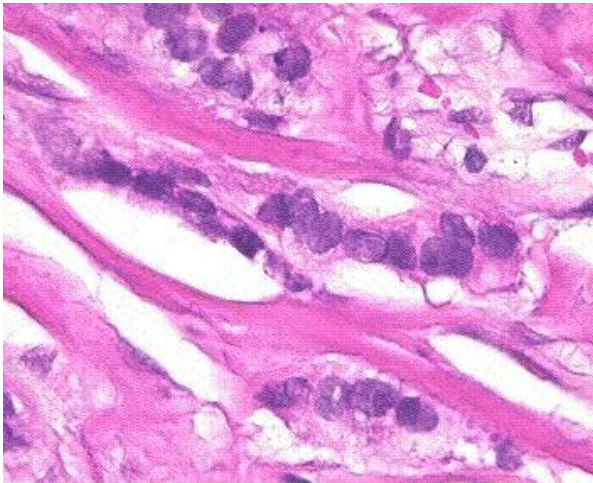

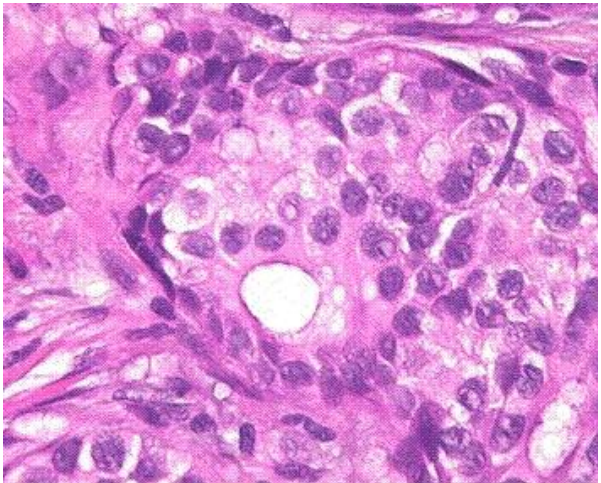

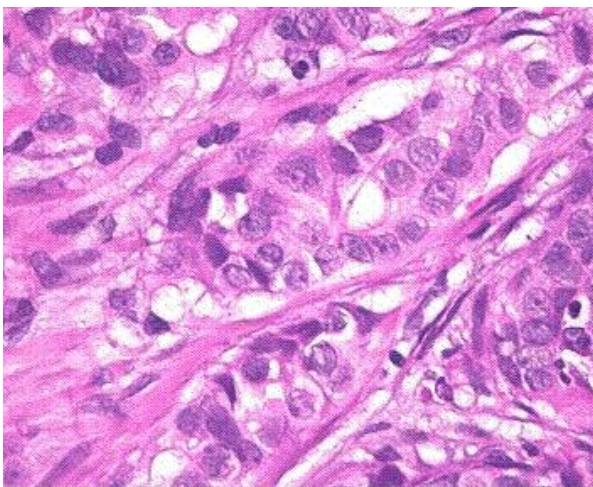

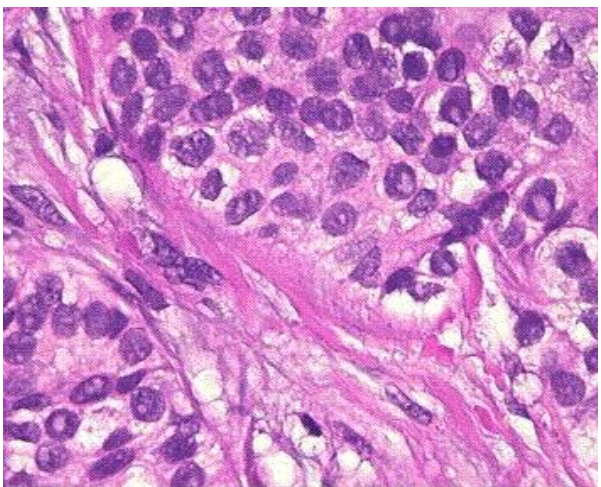

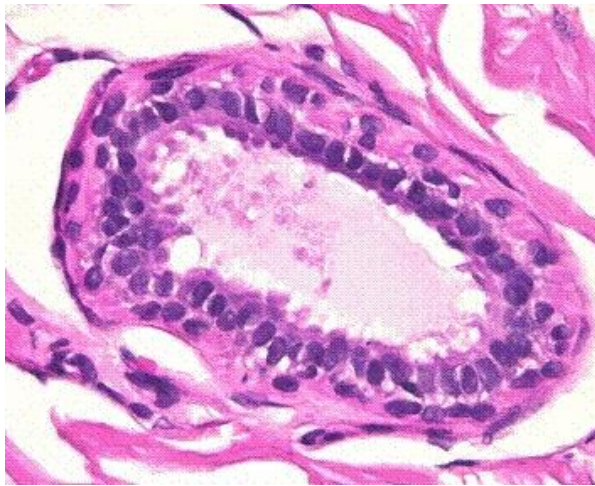

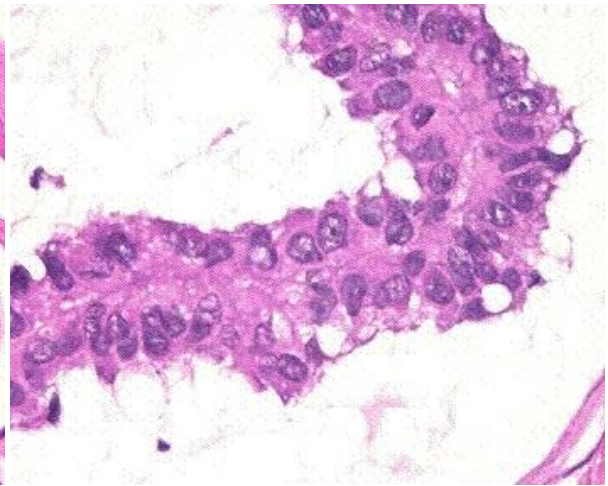

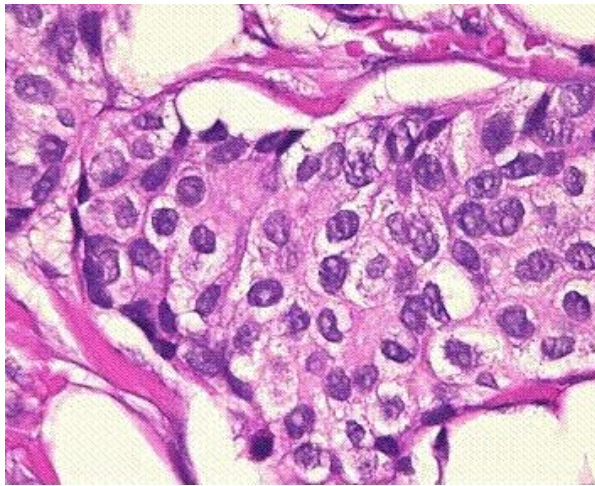

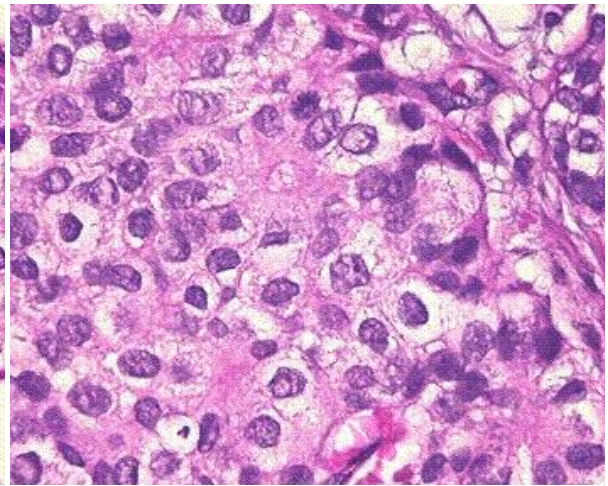

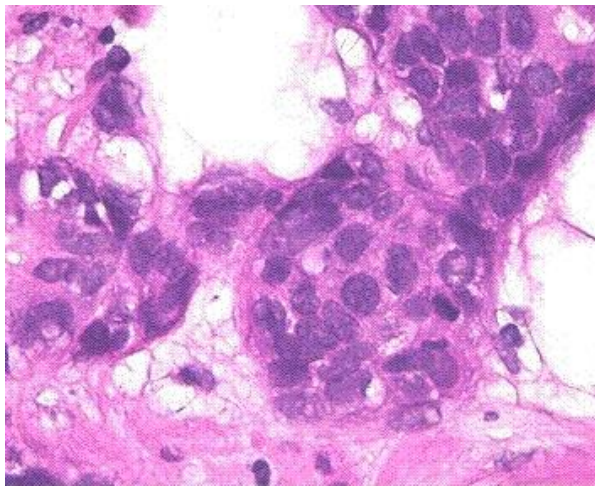

Kärnatypi grad 3 (första bilden referens)



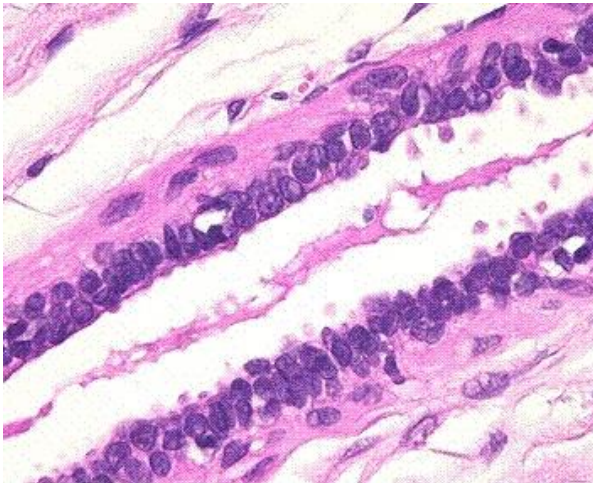

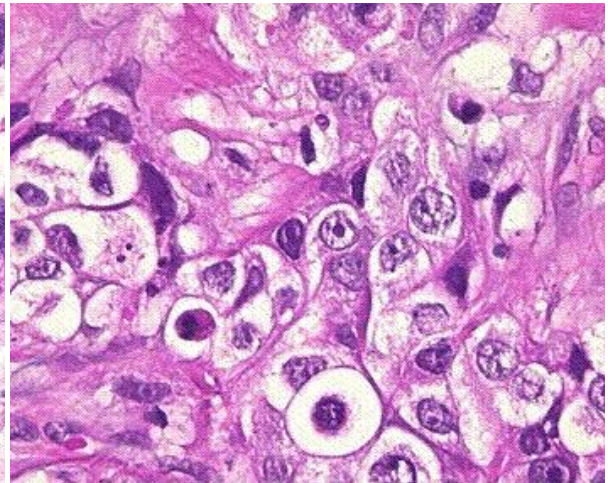

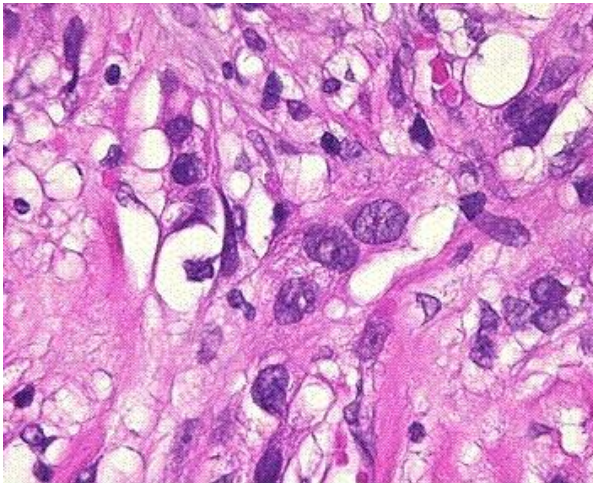

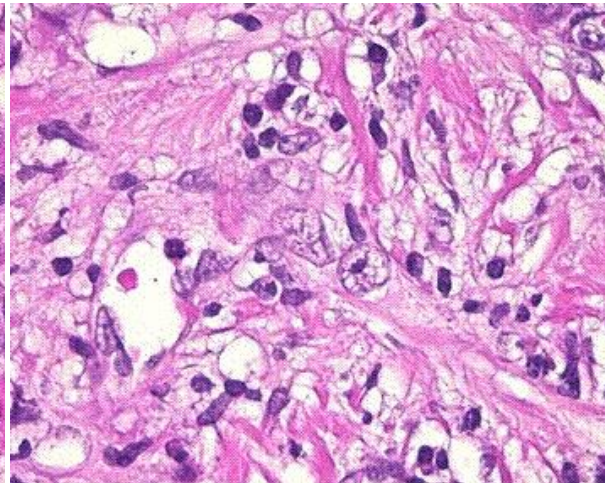

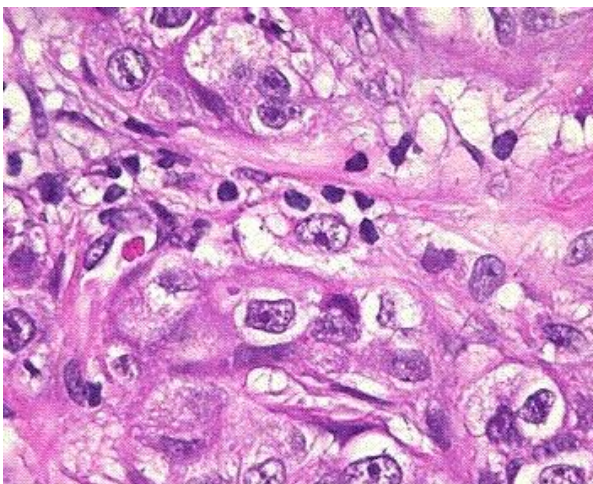

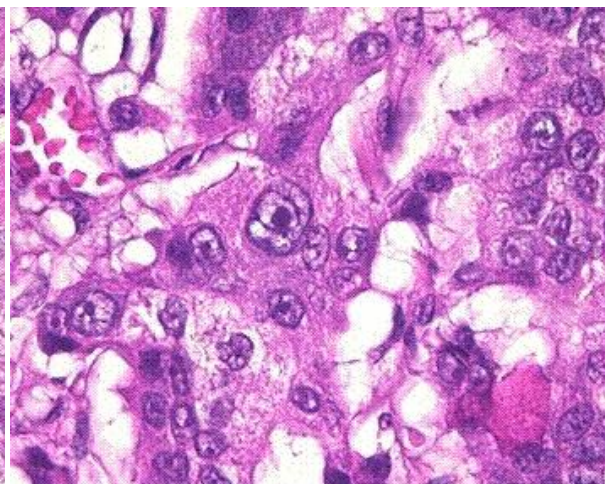

Vaskulär invasion

